

Cervix chart for sample takers in primary care

NHS Cancer Screening Programmes
Fulwood House
Old Fulwood Road
Sheffield
S10 3TH

April 2006

ISBN I 84463 034 X

Published by:
NHS Cancer Screening Programmes
Fulwood House
Old Fulwood Road
Sheffield
S10 3TH

Tel: 0114 271 1060
Fax: 0114 271 1089
Email: nhs.screening@cancerscreening.nhs.uk
Web site: www.cancerscreening.nhs.uk

© NHS Cancer Screening Programmes 2006

The contents of this document may be copied for use by staff working in the public sector but may not be copied for any other purpose without prior permission from the NHS Cancer Screening Programmes.

ISBN I 84463 034 X

Further copies of this publication are available from the Department of Health Publications Orderline quoting NHSCSP Publication No 25

Tel: 08701 555 455
Fax: 01623 724 524
Email: doh@prolog.uk.com

Typeset by Prepress Projects Ltd, Perth (www.prepress-projects.co.uk)
Printed by Charlesworth

Cervix chart for sample takers in primary care

Condition	Recommendations	Examples	
Normal cervix	Continue with call/recall as part of national screening programme		
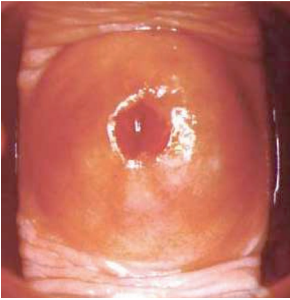

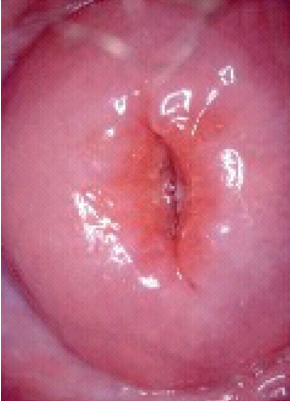

Cervical ectropion	Take cervical cytology sample as indicated by call/recall, may get some bleeding at time of taking sample Refer if symptomatic, eg postcoital bleeding, to genitourinary department (≤40 years) or gynaecology (> 40 years)		
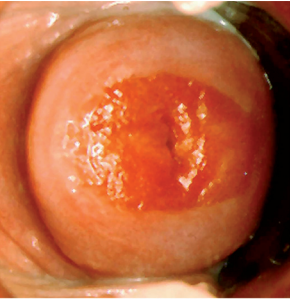

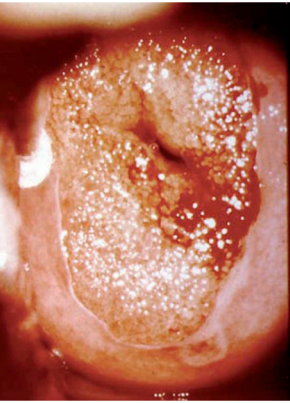

Nabothian follicles	Reassure – cervix can have varied appearance Take cervical cytology sample as indicated by call/recall If infection suspected, take swabs for culture and sensitivity		
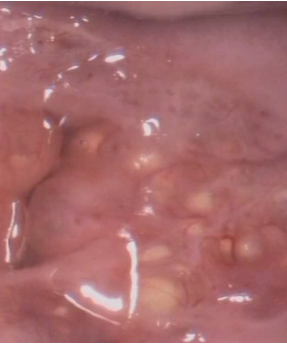

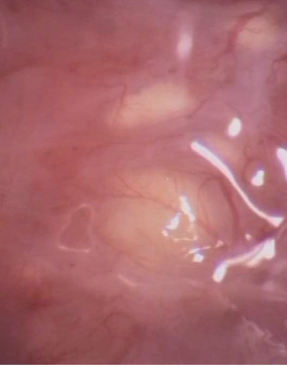

Stenosed cervix	If cytology sample adequate, no further intervention May need to use endocervical brush in addition to Cervex brush to get good cytology		
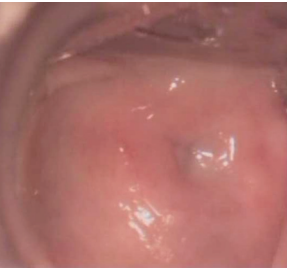

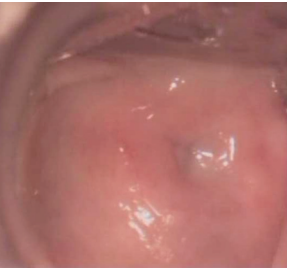

Atrophic cervix	Routine cervical cytology sample May need local/systemic oestrogen		
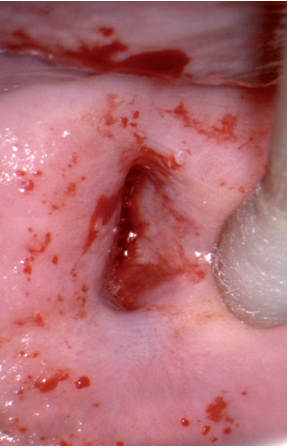

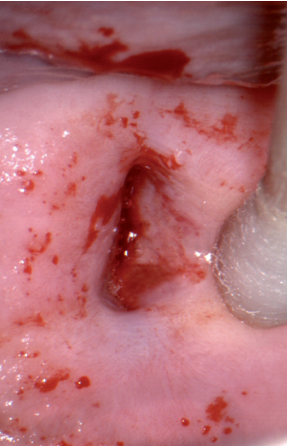

Cervical polyp	Take cervical cytology sample as indicated by call/recall (mention polyp on test request form) Refer for removal of polyp		
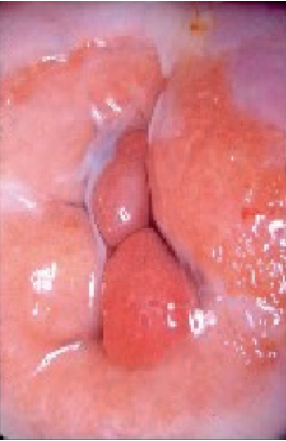

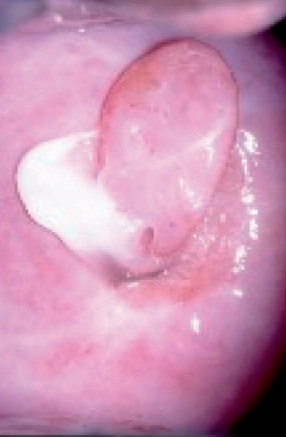

Cervical warts	Take cervical cytology sample as indicated by call/recall May have a varied appearance, often with associated warts elsewhere If warts persist, consider referral		
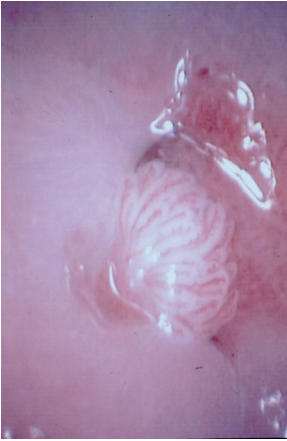

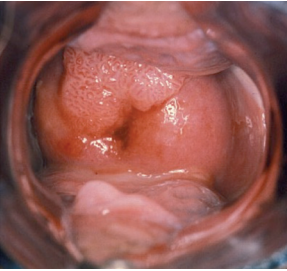

Cervicitis/vaginal discharge	Take swabs for culture and sensitivity, including <i>Chlamydia</i> Consider referral if symptoms persist after treatment		
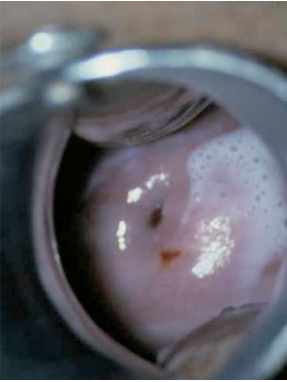

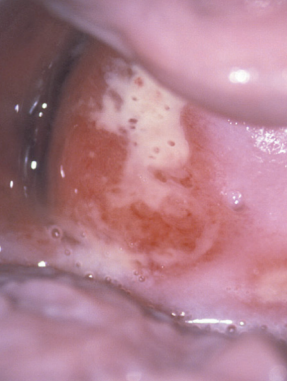

Cervical cancer	Urgent referral using cancer proforma		